FIG. 1

Fig. 2



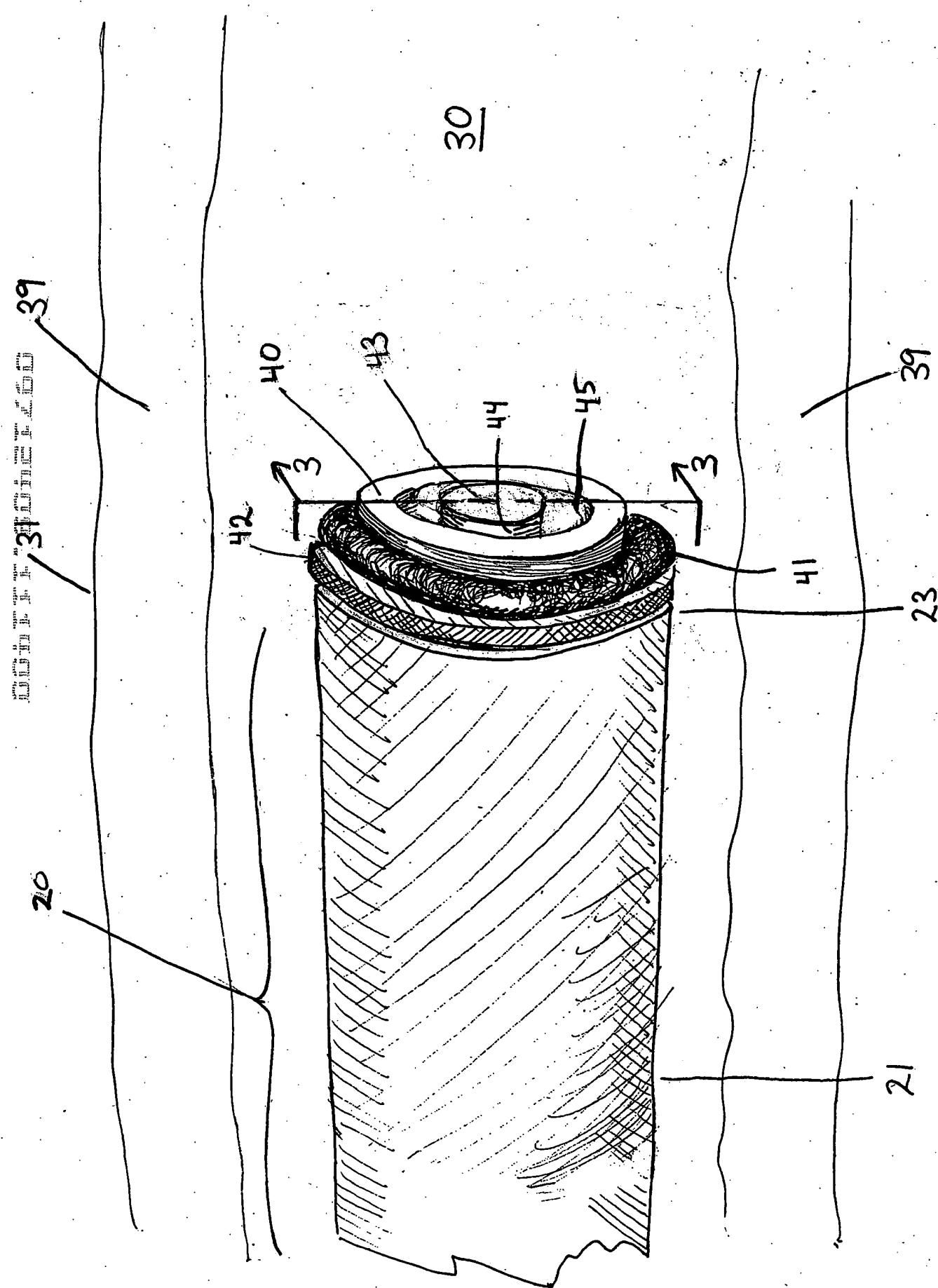

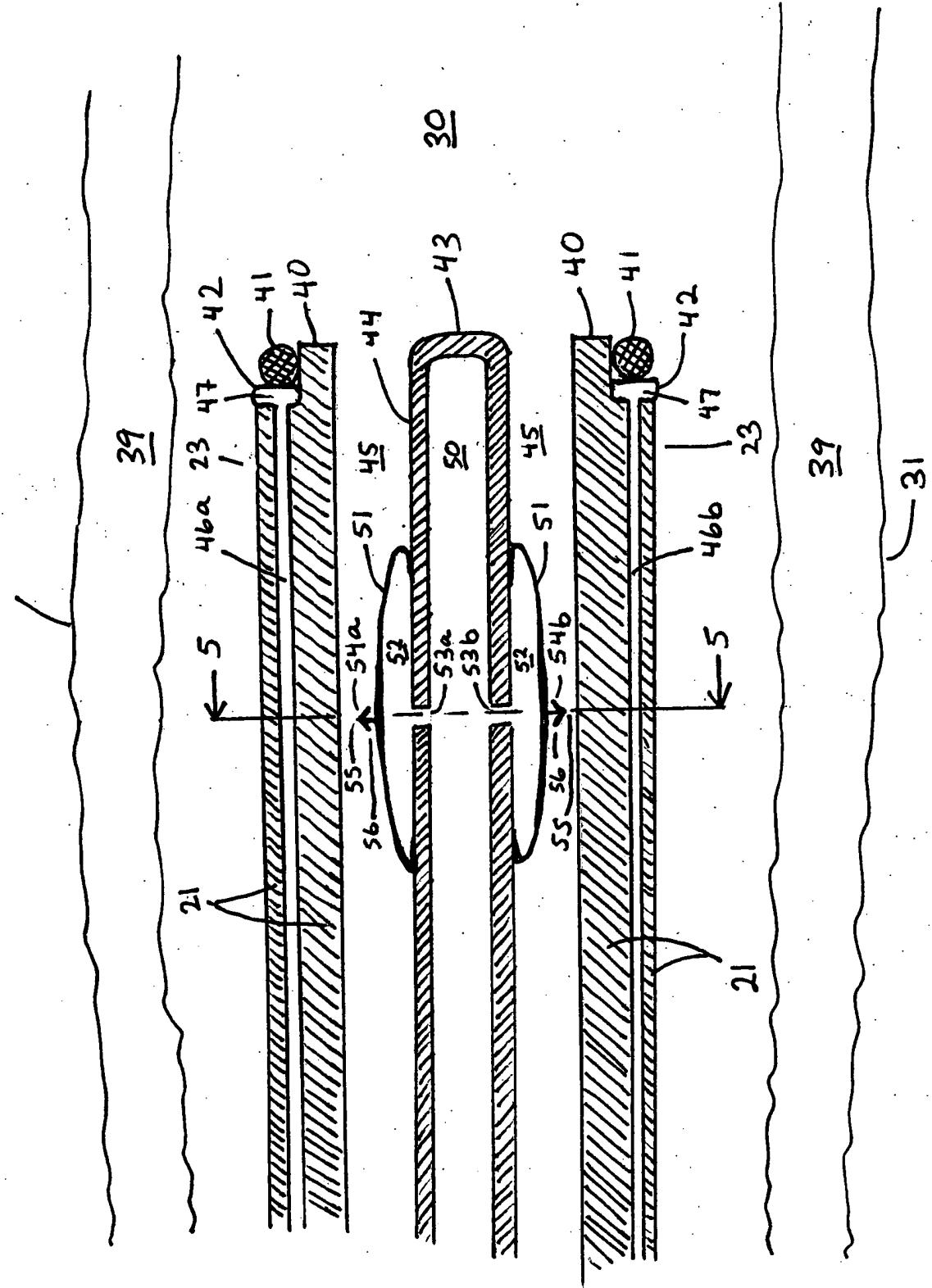

FIG. 3

the *Journal of the Royal Society of Medicine* (1958, 51, 101-102) and the *Journal of Clinical Pathology* (1958, 12, 221-222).

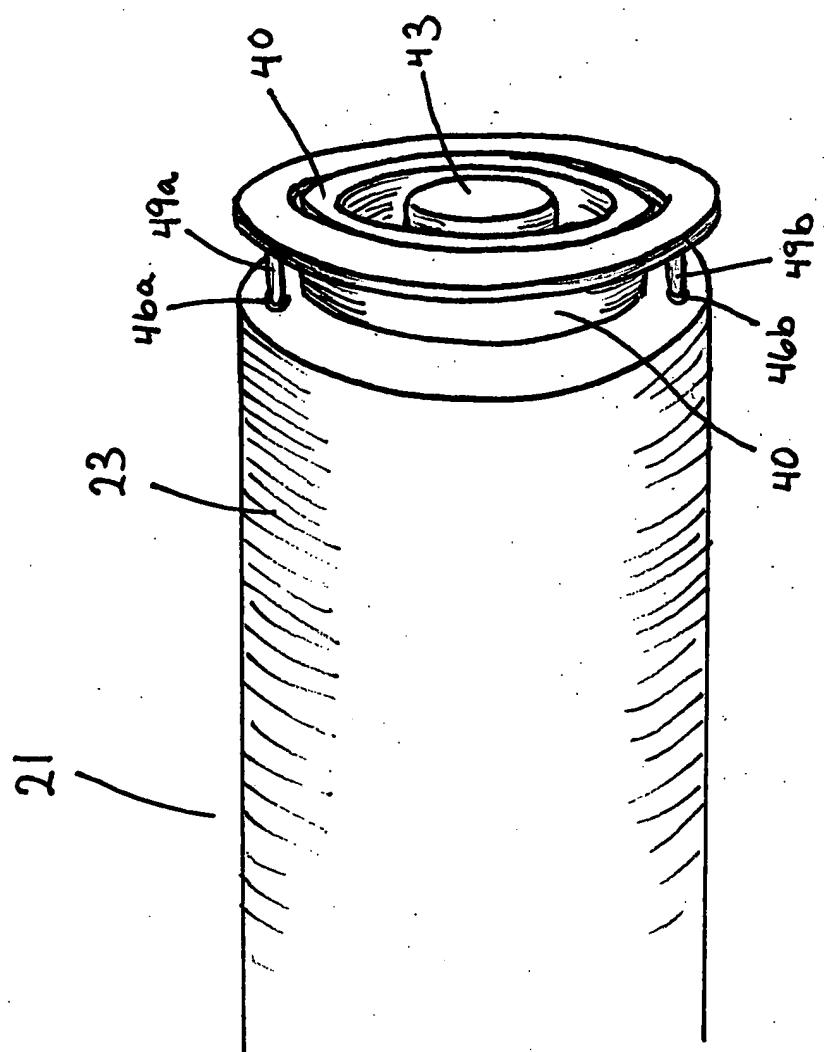

FIG. 4

FIG. 5



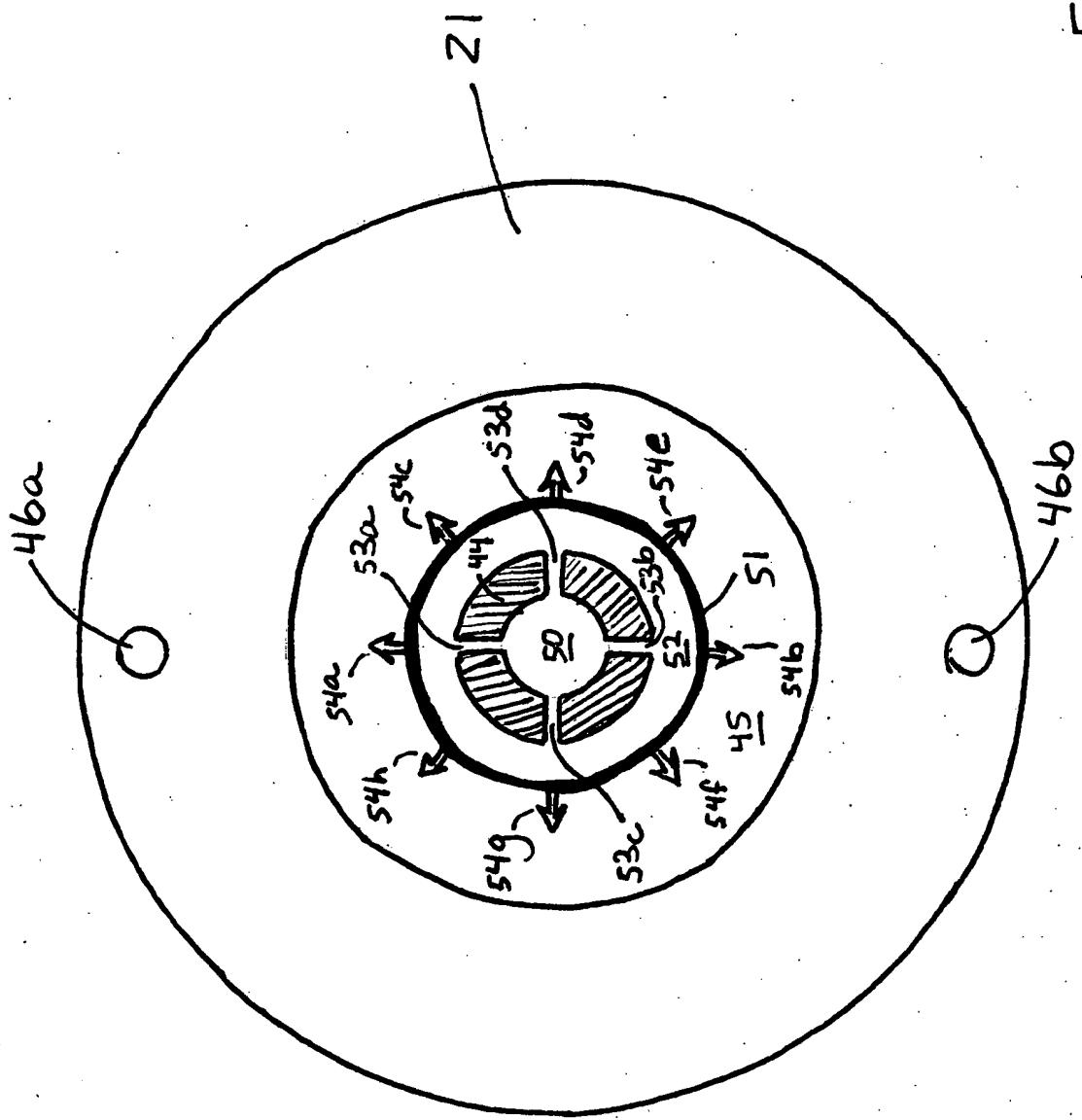

39

31 32 33 34 35 36 37 38 39 40 41 42 43 44 45 46 47 48 49 50 51 52 53 54 55 56 57 58 59 510

30

21

91

23

42

41

38

54a
51

43

55
56
91
92
93
54b
54c
54d
54e

30

9

44

44

39

31

F16.6



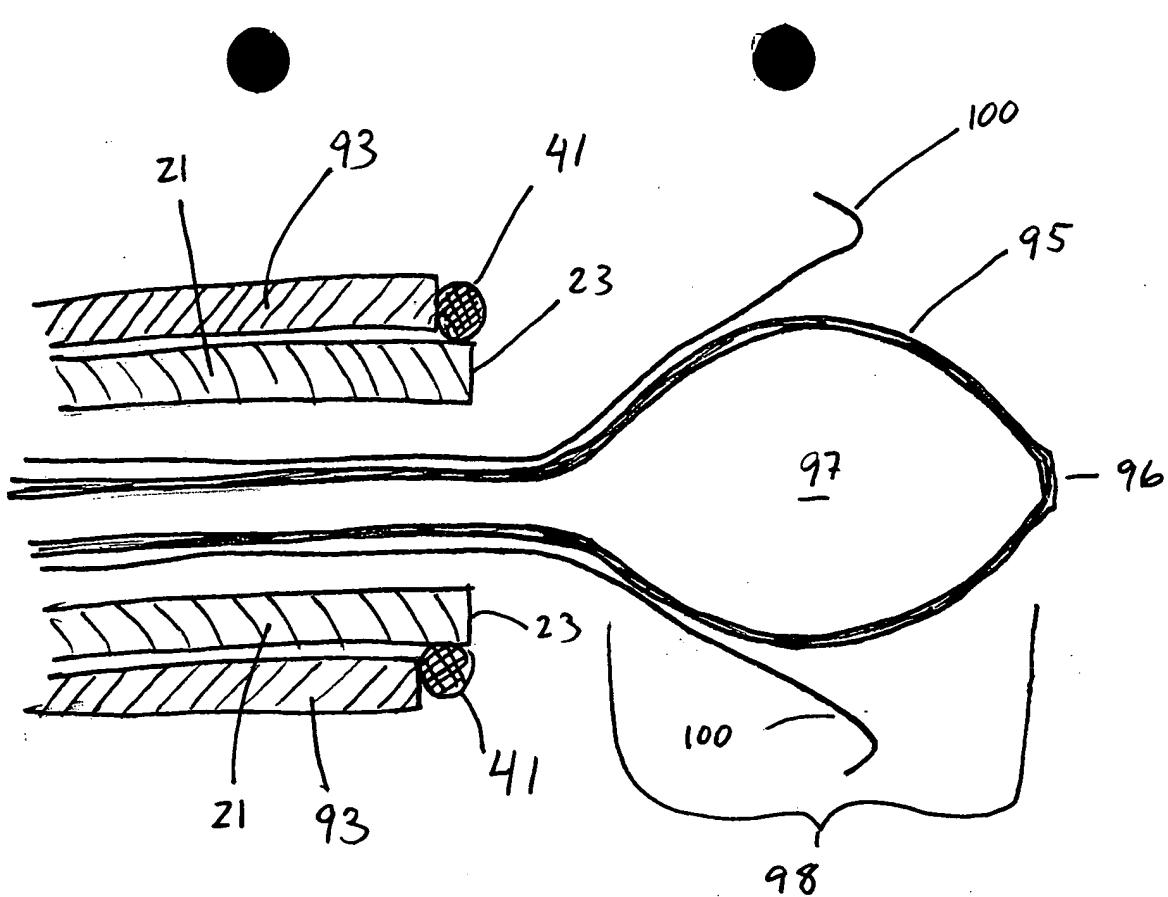

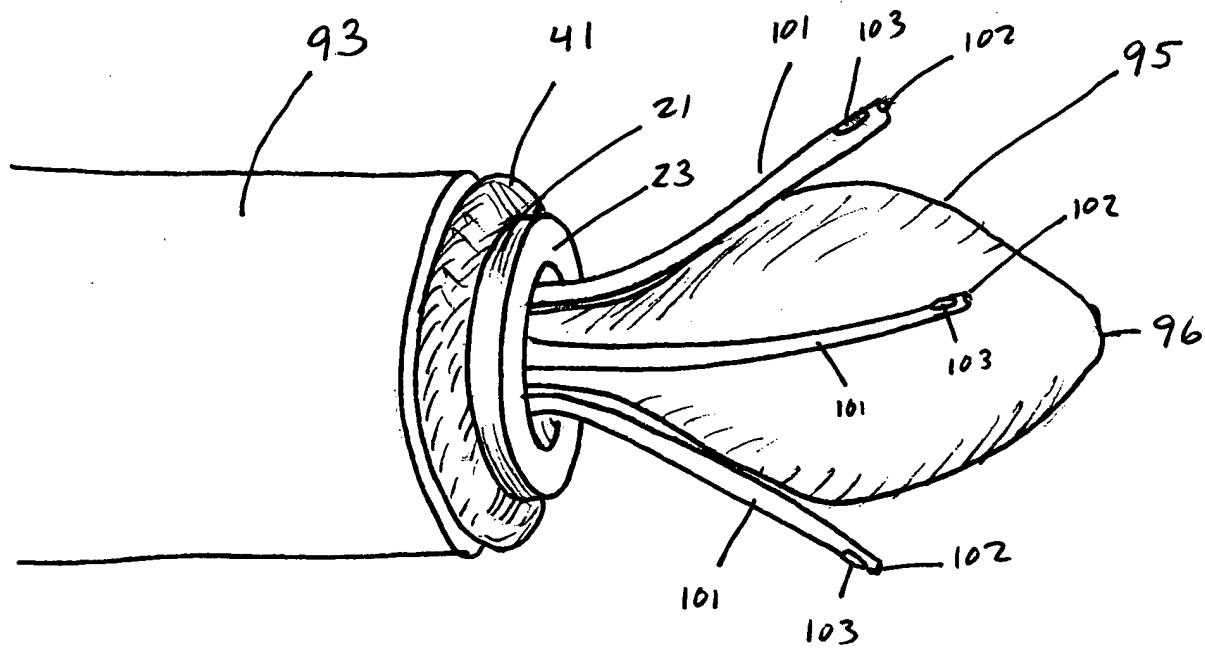

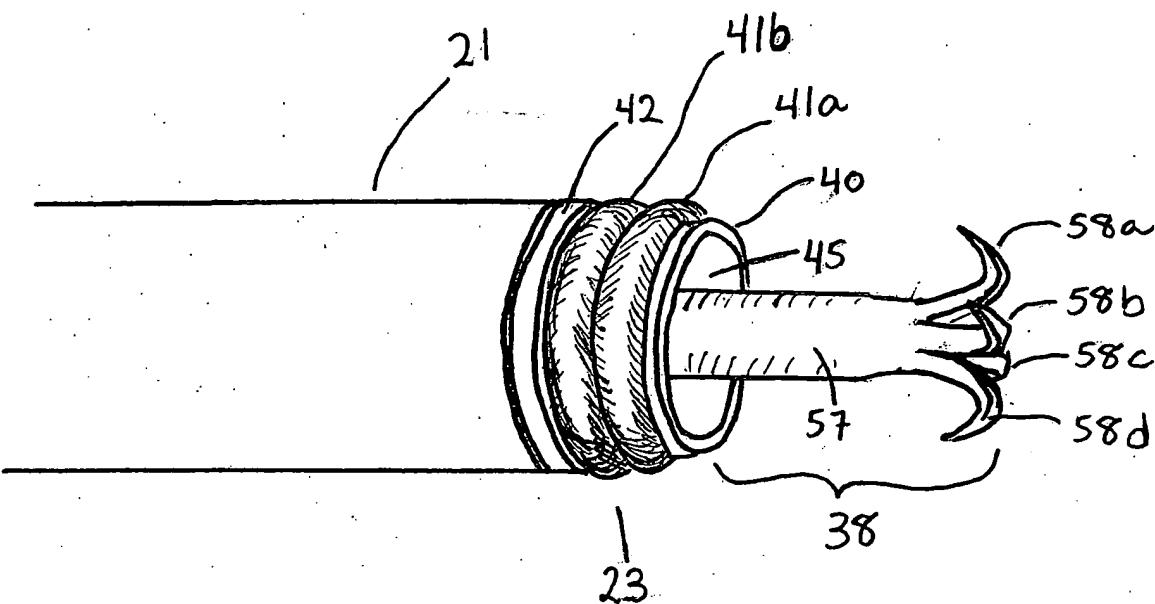

FIG. 7

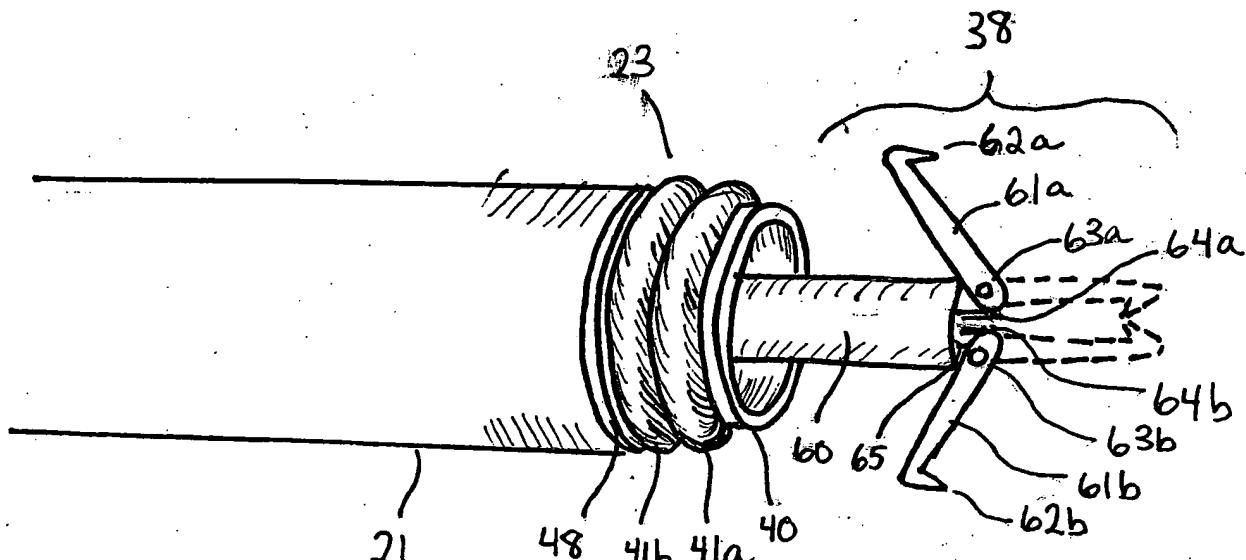

FIG. 8

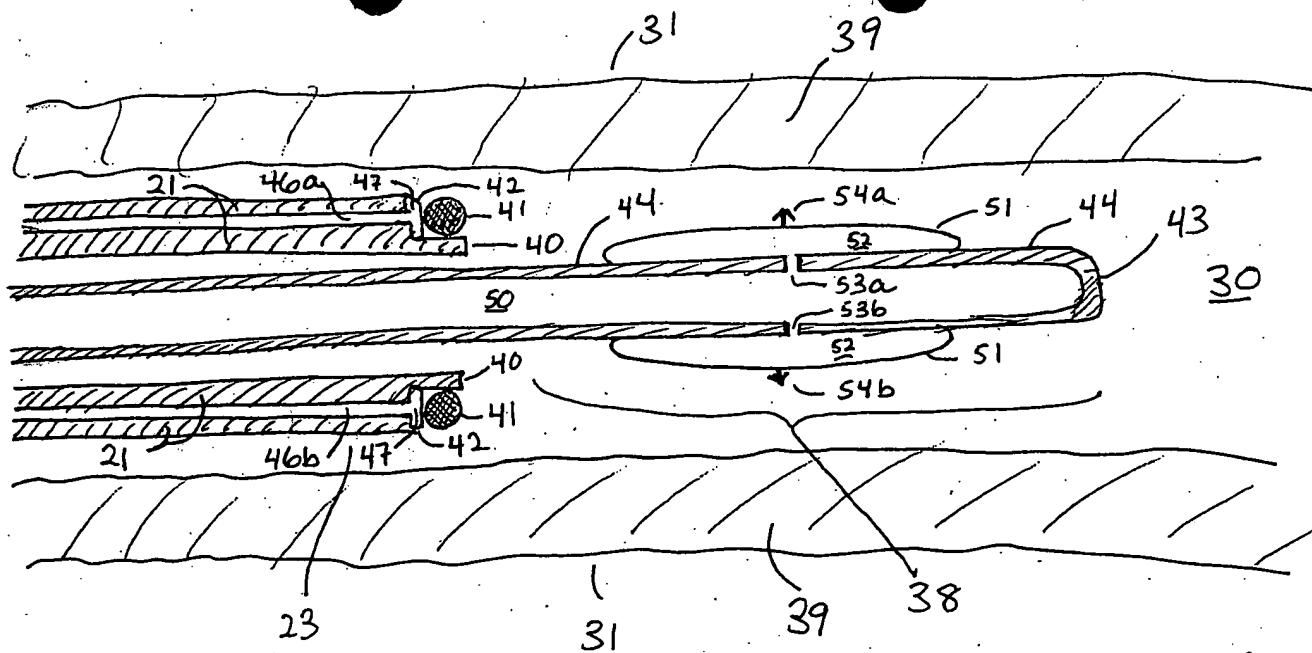

FIG. 9

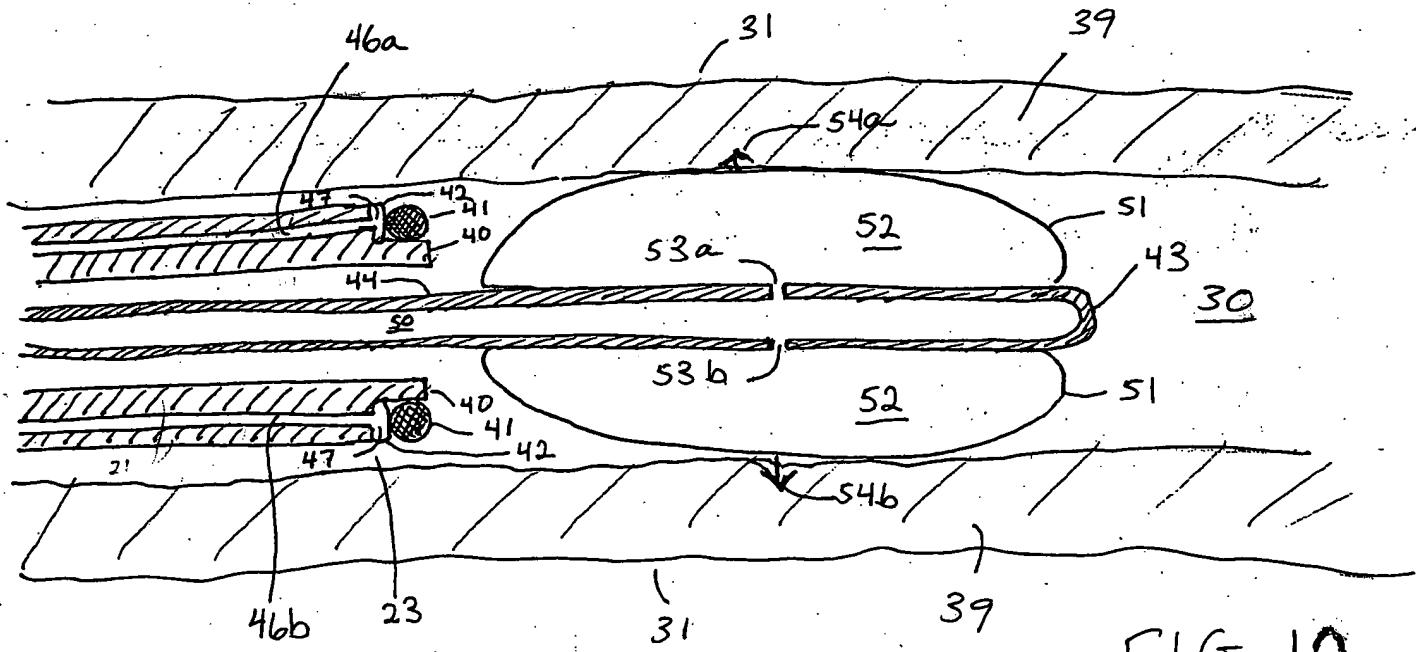

FIG. 10

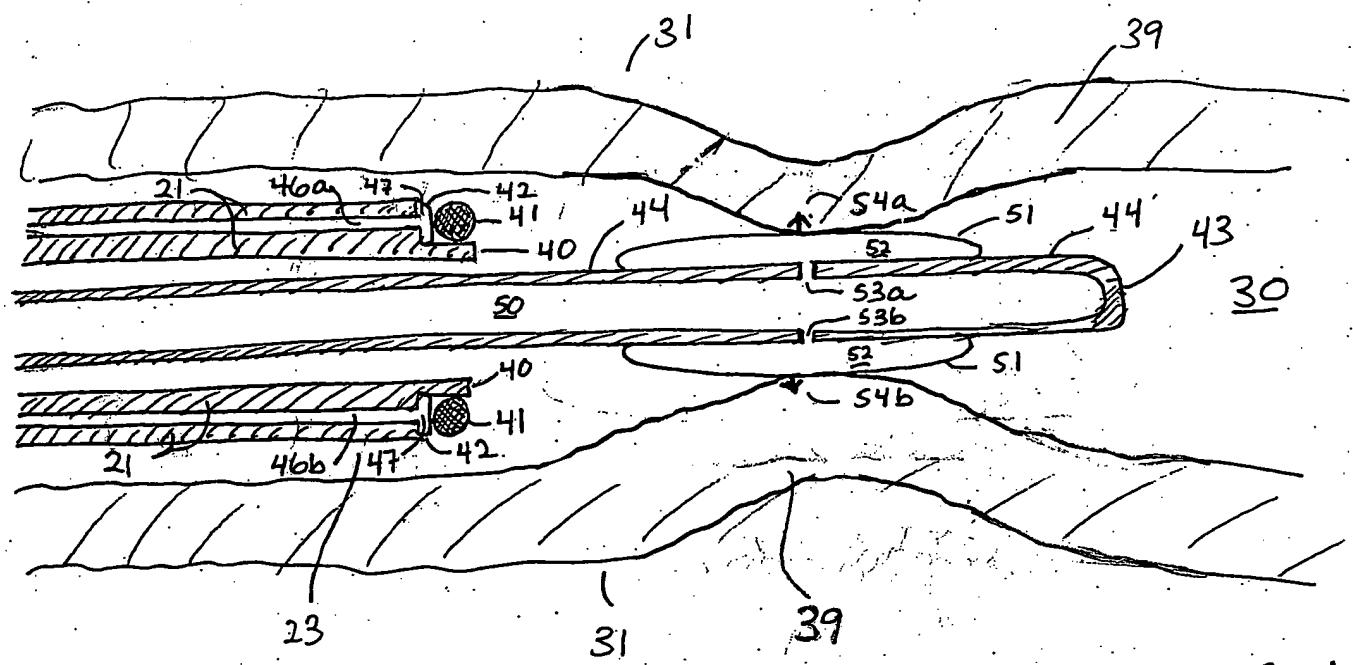

FIG. 11

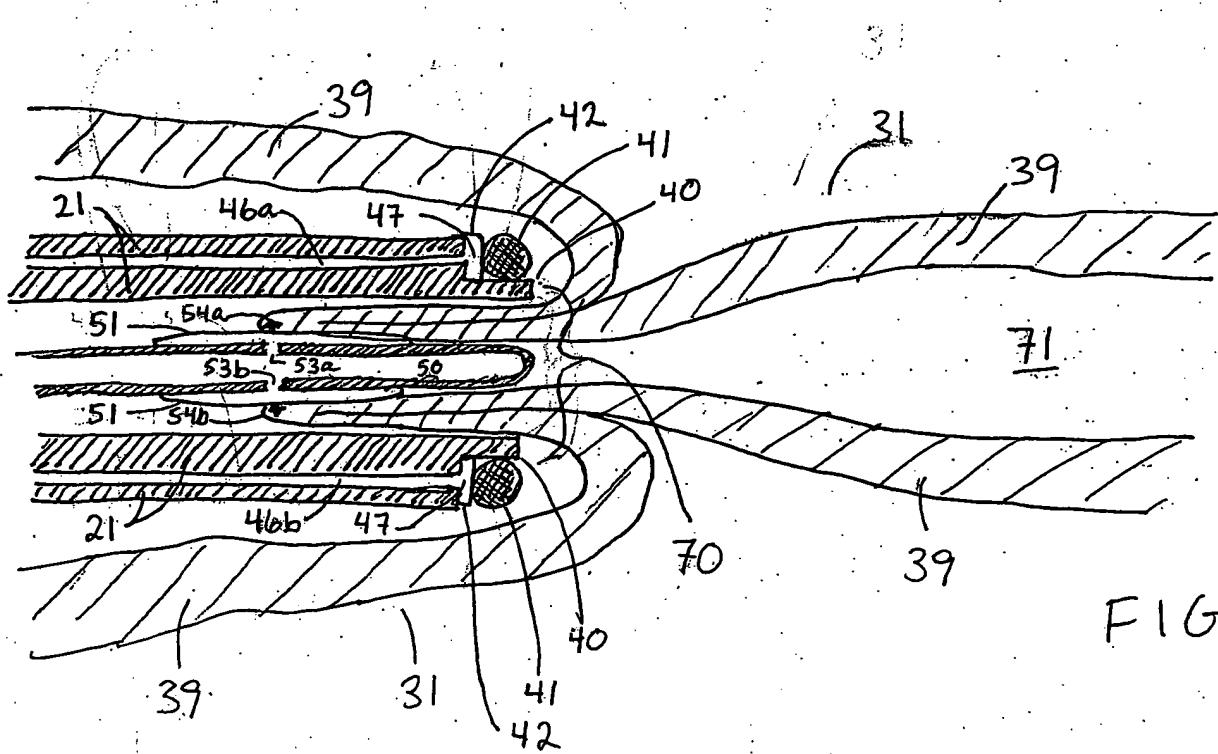

FIG. 12

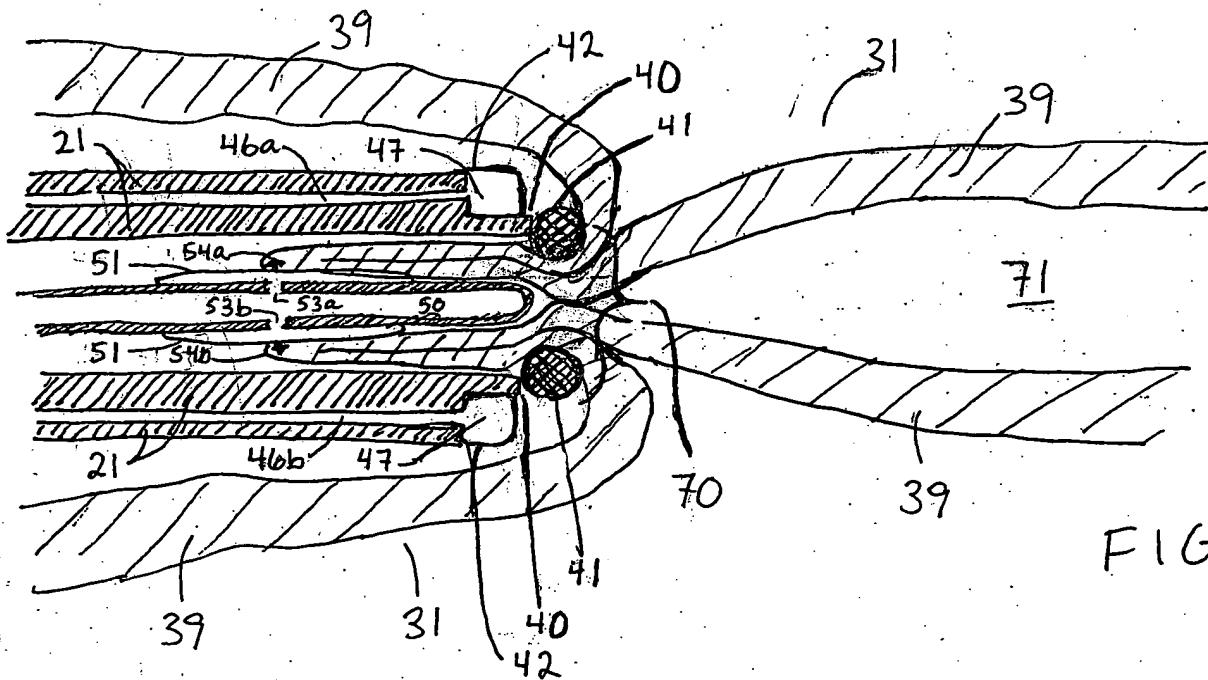

FIG. 13

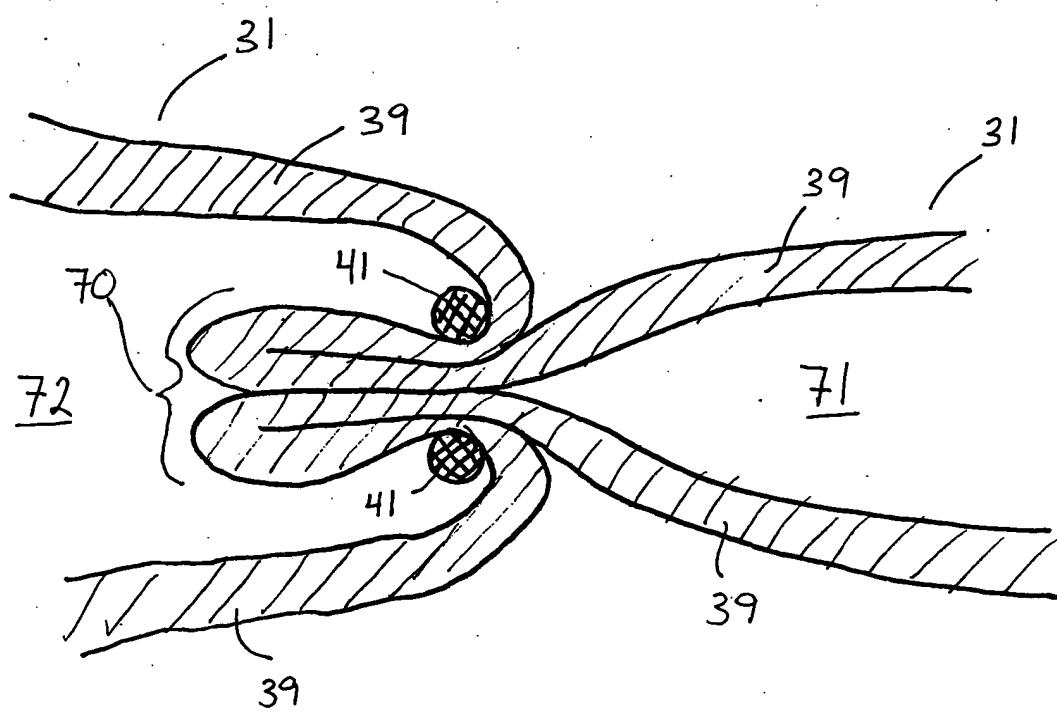

FIG. 14

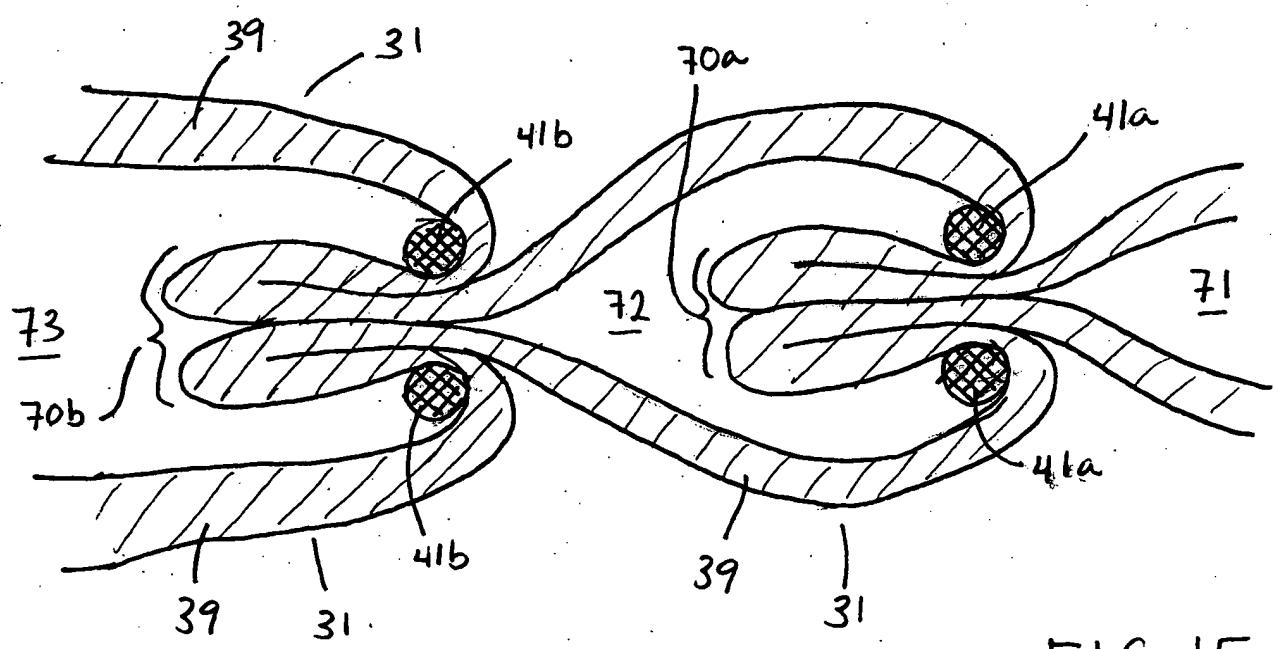

FIG. 15